

CASE REPORT

The laparoscopic transabdominal approach for resection of the large epiphrenic esophageal diverticulum

Amir Ibukić¹, Monika Mackić², Jaksa Filipović Cugura³, Karla Luzaic⁴

Received: 30 November 2022; Accepted: 15 December 2022

ABSTRACT

Background: Epiphrenic (supradiaphragmatic) esophageal diverticula are epithelial-lined mucosal pouches that protrude through the esophageal wall. Almost all of these pulsion diverticula are acquired and appear within the last 10 centimeters of the distal esophagus. Among others, the main cause of the occurrence of these gigantic diverticula is achalasia. We present a 54-year-old male patient with symptoms of large epiphrenic diverticulum, and achalasia Eckardt score 7.

Presentation of case: The results of the gastrografin swallow test, computed tomography, and esophageal manometry showed a large epiphrenic diverticulum, and therefore surgical treatment was indicated. We performed laparoscopic transhiatal diverticulectomy, Heller myotomy, hiatoplasty, and Dor fundoplication. The overall operation time was 180 minutes. While performing Heller myotomy, an iatrogenic lesion of esophageal mucosa appeared within 2 centimeters of the lower esophageal sphincter. The perforation was immediately closed with a single suture. After this, a Dor fundoplication was created. On the fifth postoperative day, a gastrografin swallow test was performed with no evidence of a suture-line leakage. On the sixth postoperative day, the patient was discharged home in good general condition.

Discussion and conclusion: Resection of esophageal diverticula by a transabdominal laparoscopic approach is a feasible method that, in the case of intraoperative incidents such as lesions of the esophageal wall, enables prompt and excellent visualisation of the lesion site. Furthermore, primary suturing of iatrogenic perforation of the distal esophagus is a feasible technique for resolving these kinds of surgical complications, also taking into account the fact that a Dor fundoplication is then created over the lesion site.

Keywords: Epiphrenic esophageal diverticulum; Iatrogenic lesion; Laparoscopic transhiatal surgery; Laparoscopic Heller myotomy; Dor fundoplication

¹ Department of Thoracoabdominal Surgery, University Hospital Center Sestre Milosrdnice, Zagreb, Croatia

² Department of Surgery, University Hospital Center Sestre Milosrdnice, Zagreb, Croatia

³ Department of Hepatobiliary Surgery, University Hospital Center Sestre Milosrdnice, Zagreb, Croatia

⁴ School of Medicine, University of Zagreb, Zagreb, Croatia

Amir Ibukić

Email: ibukic@gmail.com

ORCID 0000-0003-4390-5355

Introduction

An esophageal diverticulum is a rare condition with a reported prevalence of 0.06%-3.6%, mainly occurring in patients older than 65 years of age¹⁻⁴. However, the real prevalence is unknown since they are mostly diagnosed incidentally during endoscopic or radiographic examinations⁵.

According to their location, they are classified as proximal, midesophageal, or epiphrenic diverticula^{6,7}. In the literature, conditions such as achalasia, diffuse esophageal spasm, and hypertensive lower esophageal sphincter (LES) are motility abnormalities associated with epiphrenic diverticulum⁸. The most commonly noted symptoms are dysphagia and regurgitation⁵.

Presently, there are no guidelines for standard treatment⁵. Indications for surgical treatment include patients whose quality of life is impaired and patients with life-threatening conditions, such as recurrent aspiration pneumonia⁵. The most commonly used technique in surgery for esophageal diverticula is the transabdominal laparoscopic approach⁹.

We report a case of the large epiphrenic esophageal diverticulum that was treated surgically via the transabdominal laparoscopic approach. During the procedure, while performing Heller myotomy, iatrogenic perforation of the distal esophagus occurred. The site of the lesion was successfully closed by primarily suturing.

Case Presentation

A 54-year old male patient was admitted to our department with a history of progressively worsening dysphagia, accompanied by food regurgitation, and hoarseness. The patient underwent a gastrografin swallow test, a computed tomography (CT) scan, a manometry test, and upper gastroesophageal endoscopy, which revealed a large diverticulum located on the right side of the distal end of the esophagus. The location of the diverticulum was estimated to

be about 35 centimeters (cm) from the incisors. The diverticulum was measured and found to be 6x3cm (Figure 1). In addition, achalasia, Eckard score 7 was diagnosed. Surgery was indicated by the size of the diverticulum and the severity of the patient's symptoms.

We performed transabdominal laparoscopic transhiatal diverticulectomy and consecutive Heller myotomy, hiato-plasty, and a Dor fundoplication. A laparoscopic surgical approach was applied using a camera port, three working trocar ports, and a Nathanson retractor. First, the abdominal and lower mediastinal parts of the esophagus were mobilized using a LigaSure® device. A large epiphrenic diverticulum was identified intraoperatively, measuring in diameter approximately 4 cm (Figure 2). The diverticulum was dissected and removed with a two Endo GIA® 45 millimeter (mm) three line stapler (Figure 3).

While performing Heller myotomy, a small iatrogenic lesion of esophageal mucosa appeared within 2 cm of the LES (Figure 4). The perforation was closed with a single Vicryl® 2-0 suture (Figure 5). After this, an anterior partial fundoplication of Dor was created. The Dor fundoplication covered the sutured myotomy area and stapled line (Figure 6).

The abdominal cavity was drained with a single silicone drain, in the subhepatic space. The resected diverticulum has been sent for pathohistological analysis. The overall operative time was 180 minutes. On the fifth postoperative day a gastrografin swallow test was performed (Figure 7). There was no evidence of a suture-line leakage, therefore on the sixth postoperative day the patient was discharged in good general condition.

The result of the pathohistological analysis revealed a 4x3.5 cm esophageal diverticulum. Histologically, the lumen contained the remains of undigested material (food). The squamous epithelium was partially desquamated and inflamed. All the layers of the diverticular wall contained abundant mixed inflammatory infiltrates.

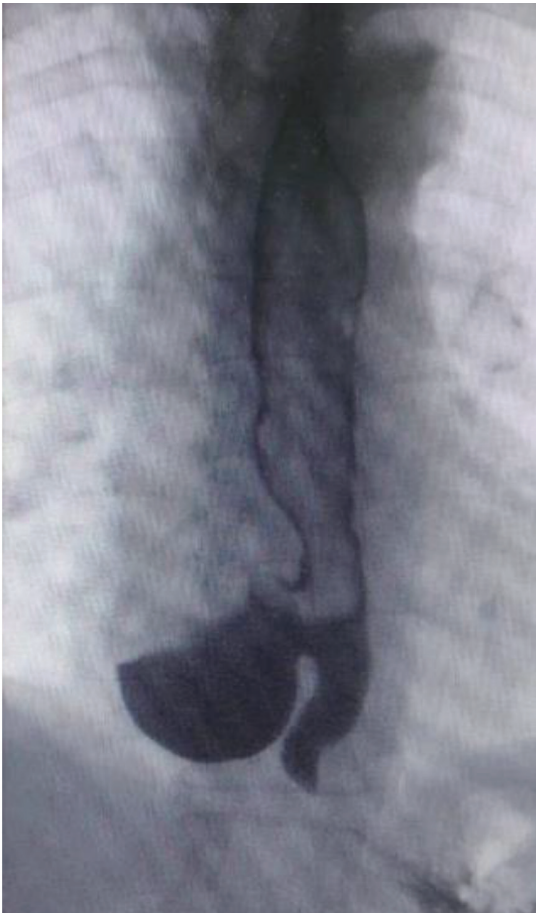

Figure 1: Gastrografin swallow test showing a large epiphrenic diverticulum.

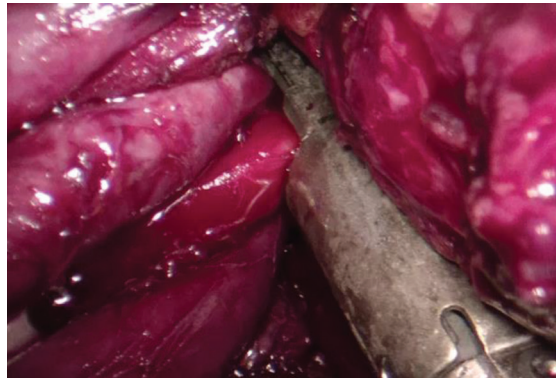

Figure 3. Endo GIA stapler resection of the epiphrenic diverticulum.

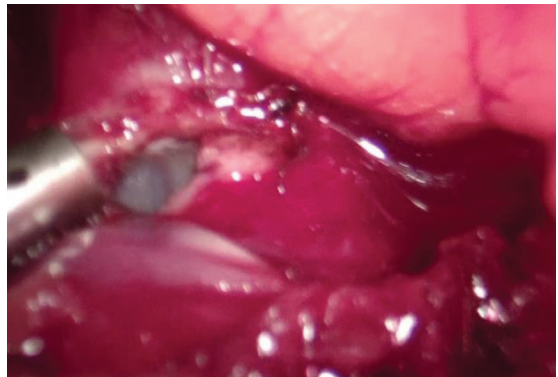

Figure 4. Location of the esophageal perforation.

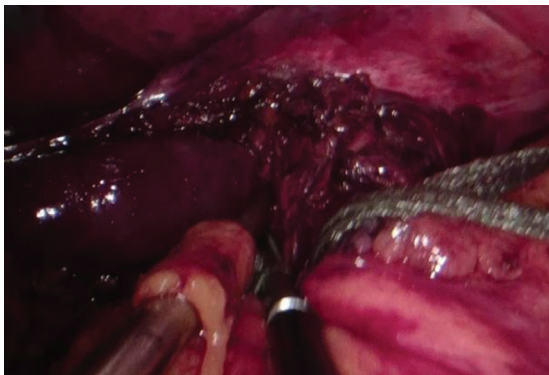

Figure 2. Intraoperative finding of an epiphrenic diverticulum.

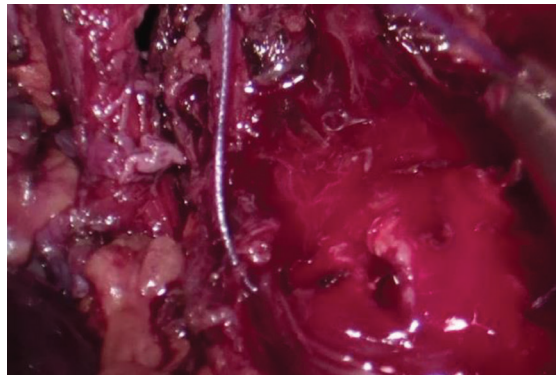

Figure 5. Perforation closure with Vicryl stitches.

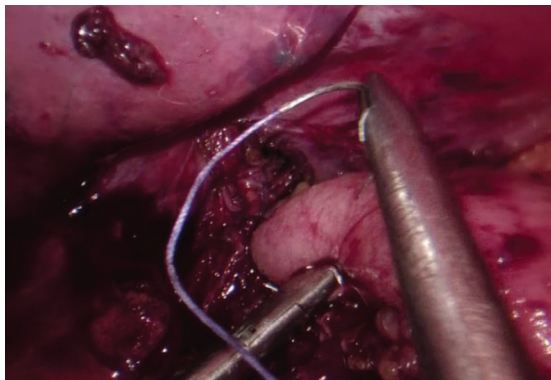

Figure 6. Dor fundoplication.

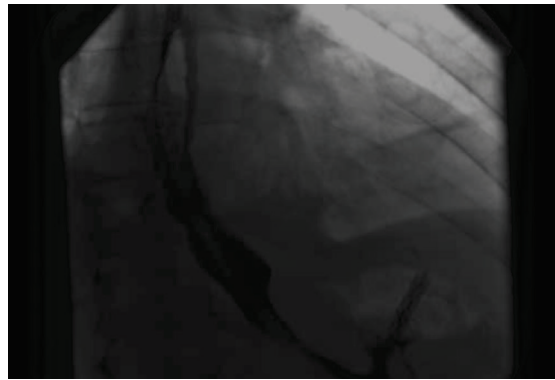

Figure 7. Postoperative control gastrografen swallow test.

Discussion

An epiphrenic diverticulum is a pulsion diverticulum, defined by the herniation of mucosa and submucosa through the muscle layers of the esophagus¹⁰. In the present case, the histopathological findings revealed an inflammatory infiltrate in the diverticular wall. The protrusion was on the right side, within 10 cm of the esophagus, as is reported most often^{8,10}. The diverticulum in the present case was considered to be associated with achalasia which had caused severe motility abnormalities and symptoms of dysphagia and regurgitation.

Since the patient presented with non-specific clinical manifestations, the differential diagnosis was comprehensive. It included other esophageal diverticula, such as Zenker or traction diverticula, acid reflux, hiatal hernia, benign tumors, and esophageal cancer¹¹.

Preoperatively, our diagnostic algorithm included medical history, a gastrografen swallow test, a CT, upper gastroesophageal endoscopy, and esophageal manometry. We performed a contrast swallow test, which is able to determine the exact size, location, and the distance from the gastroesophageal junction of the diverticulum¹². An endoscopy examination was performed, to exclude multiple diverticula and cancer^{8,12}.

The indications for surgery have still not been defined, mainly for patients with mild or absent symptoms¹². Most authors suggest that asymptomatic patients and patients diagnosed with small diverticula should not be treated surgically due to the small risk of cancer, adverse complications, and aspiration¹³⁻¹⁵. In our case, surgery was indicated due to the large size of the diverticulum and the progression of the patient's symptoms.

In 1998, Rosati et al. first reported the results of laparoscopic transhiatal diverticulectomy, esophageal myotomy, and partial fundoplication in four patients with a symptomatic epiphrenic diverticulum¹⁶. The postoperative period was uneventful, with adequate clinical controls¹⁶.

Currently, laparoscopic transhiatal diverticulectomy is considered to be a safe and effective procedure with satisfactory long-term outcomes¹⁷. One of the main advantages of the laparoscopic approach is the better exposure of the gastroesophageal junction, which allows the performance of myotomy and fundoplication¹².

We also performed laparoscopic transhiatal diverticulectomy, Heller myotomy, hiatoplasty, and a Dor fundoplication. However, while performing the Heller myotomy, a small iatrogenic esophageal perforation was noted within 2 cm of the LES.

Esophageal perforation, a major complication of laparoscopic Heller myotomy, occurs in 7% of patients¹⁸. At this time, there are still no guidelines, only management options: conservative, surgical, or an endoscopic approach with clipping, suturing, or stenting¹⁹. Since we recognized the perforation intraoperatively, we decided to suture the lesion laparoscopically with a single suture. We want to emphasize that cervicostomy or gastrostomy is not necessary when a primarily esophageal perforation occurs. Primary suturing of the esophageal perforation site is the method of choice when a lesion is noted intraoperatively. Therefore, in order to recognize intraoperative complications early, adequate visualization of the lesion is essential. Subsequently, primary suturing of an iatrogenic esophageal perforation is advised.

Transabdominal laparoscopic resection of esophageal diverticula is a widely used surgical technique. It allows prompt and excellent visualisation of possible lesions and also enables necessary surgical interventions. Primary suturing is a feasible technique for resolving such iatrogenic esophagus perforations, also taking into account that a Dor fundoplication is then created over the lesion site. Postoperatively, a significant improvement is expected in terms of quality of life.

Conflicts of interest

The authors have no relevant financial or non-financial interests to disclose.

References

1. Onwugbufor MT, Obirize AC, Ortega G, Allen D, Cornwell EE, Fullum TM. Surgical management of esophageal diverticulum: A review of the Nationwide Inpatient Sample database. *Journal of Surgical Research*. 2013;184:120-5.
2. Watanabe S, Matsuda K, Arima K, Uchida Y, Nishioka M, Haruo T, et al. Detection of Subclinical Disorders of the Hypopharynx and Larynx by Gastrointestinal Endoscopy. *Endoscopy*. 1996;17:295-8.
3. Hoghooghi D, Coakley F v., Breiman RS, Qayyum A, Yeh BM. Frequency and etiology of midesophageal diverticula at barium esophagography. *Clin Imaging*. 2006;30:245-7.
4. Balci B, Kilinc G, Calik B, Akbulut G. Robotic-Assisted Transthoracic Esophageal Diverticulectomy. *JSLs*. 2018;22:2.
5. Rosati R, Fumagalli U, Elmore U, de Pascale S, Massaron S, Peracchia A. Long-term results of minimally invasive surgery for symptomatic epiphrenic diverticulum. *Am J Surg*. 2011;201:132-5.
6. Sommer R, Machado Grossi JV, Grossi Harada GR, Seabra MK, Cavazzola LT, Seabra AP. Treatment of Giant Esophageal Epiphrenic Diverticulum Using Robotic-Assisted Surgery. *CRSLS: MIS Case Reports from SLS*. 2021;9(1):e2021.00068.
7. Thomas ML, Anthony AA, Fosh BG, Finch JG, Maddern GJ. Oesophageal diverticula [Internet]. Vol. 88, *British Journal of Surgery*. 2000. Available from: www.bjs.co.uk
8. Nehra D, Lord R v, Demeester TR, Rg Theisen J, Peters JH, Crookes PF, et al. Physiologic Basis for the Treatment of Epiphrenic Diverticulum. 2002.
9. Kang DK. Single-port video-assisted thoracoscopic surgery for a huge epiphrenic esophageal diverticulum. *J Thorac Dis*. 2017;9:E10-3.
10. Orringer MB. Epiphrenic diverticula: Fact and fable. Vol. 55, *The Annals of Thoracic Surgery*. 1993. p. 1067-8.
11. World Cancer Research Fund International. Colorectal cancer statistics [Internet]. *Cancer Statistics*. 2022. Available from: <https://www.wcrf.org/cancer-trends/colorectal-cancer-statistics/>
12. Soares R, Herbella FA, Prachand VN, Ferguson MK, Patti MG. Epiphrenic Diverticulum of the Esophagus. From Pathophysiology to Treatment. Vol. 14, *Journal of Gastrointestinal Surgery*. 2010. p. 2009-15.

13. Herbelli FAM, Patti MG. Modern pathophysiology and treatment of esophageal diverticula. Vol. 397, Langenbeck's Archives of Surgery. 2012. p. 29-35.
14. Melman L, Quinlan J, Robertson B, Brunt LM, Halpin VJ, Eagon JC, et al. Esophageal manometric characteristics and outcomes for laparoscopic esophageal diverticulectomy, myotomy, and partial fundoplication for epiphrenic diverticula. Surg Endosc. 2009;23:1337-41.
15. Benacci JC, Deschamps C, Trastek VF, Allen MS, Daly RC, Pairolero PC. Epiphrenic diverticulum: Results of surgical treatment. Ann Thorac Surg. 1993;55:1109-14.
16. Rosati R, Fumagalli U, Bona S, Bonavina L, Peracchia A. Diverticulectomy, Myotomy, and Fundoplication Through Laparoscopy A New Option to Treat Epiphrenic Esophageal Diverticula? 1998;227.
17. András L, Paszt A, Simonka Z, Ábrahám S, Rosztóczy A, Lázár G. Laparoscopic Surgery for Epiphrenic Esophageal Diverticulum. JSLS. 2018;1:22.
18. Alhajjaj GM, Altaweel FY, Alqunais RA, Alshammasi ZH, Alshomimi SJ. Iatrogenic esophageal perforation after laparoscopic heller's myotomy treated successfully with endoscopic stent: Case report and literature review. American Journal of Case Reports. 2021;22(1).
19. Rozwadowski S, Internullo E. Iatrogenic oesophageal perforation. Vol. 5, Shanghai Chest. AME Publishing Company; 2021.